dissezione classica del cervello adulto



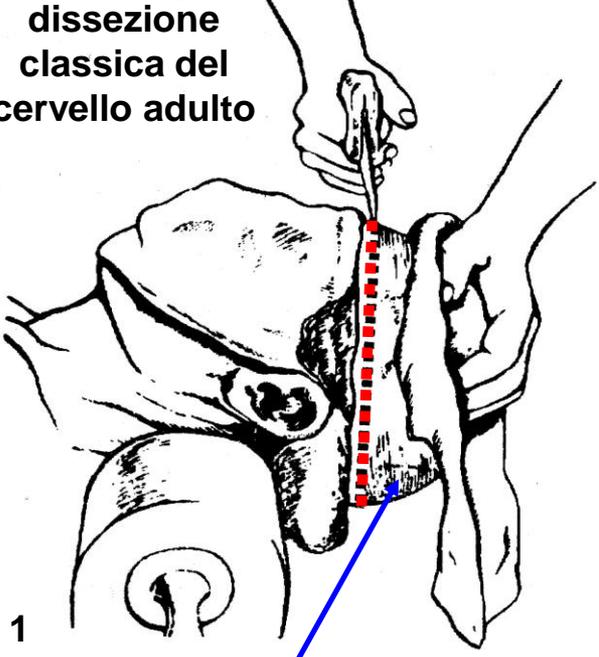

1

Volta Cranica



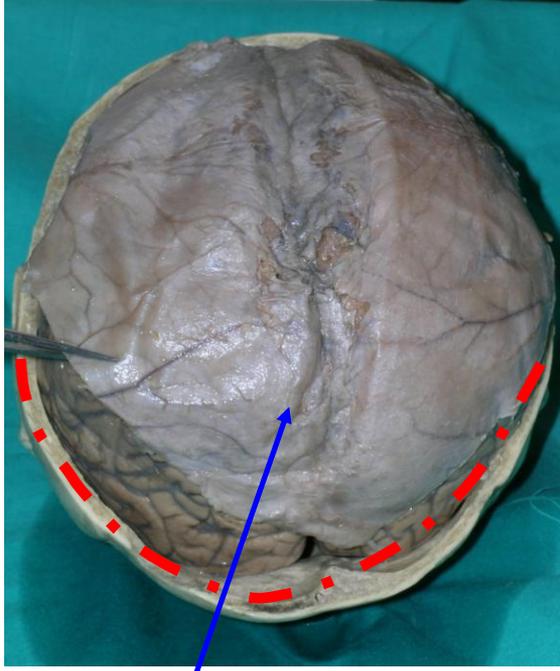

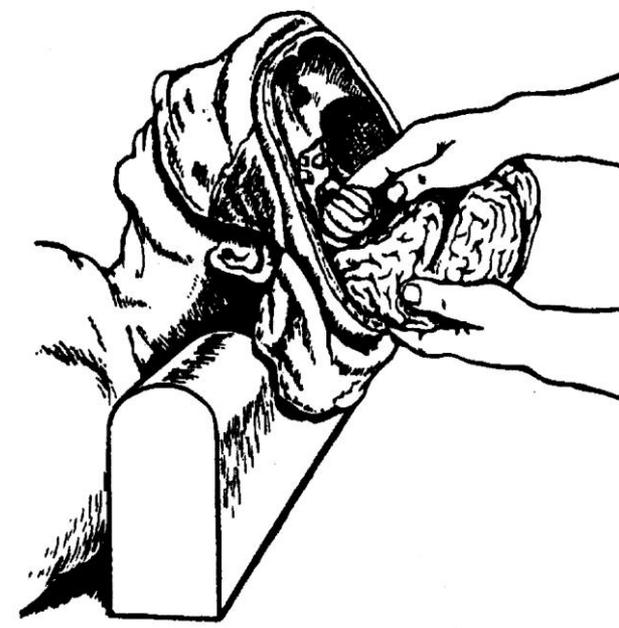

2

Sacco Durale



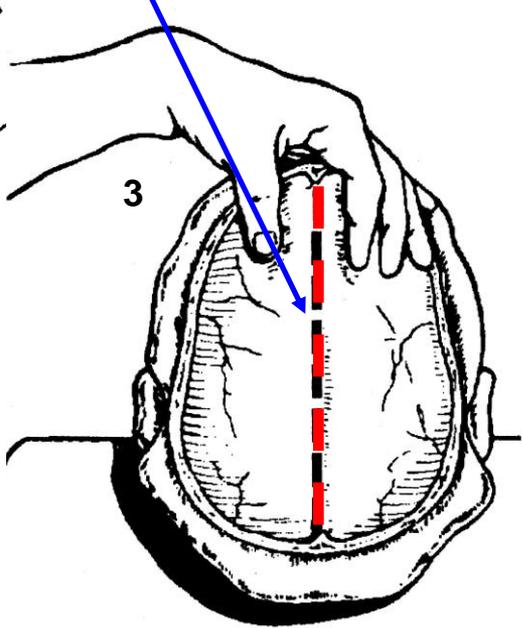

3

Sacco Durale

cervello fetale danneggiato (circoli) durante la dissezione classica

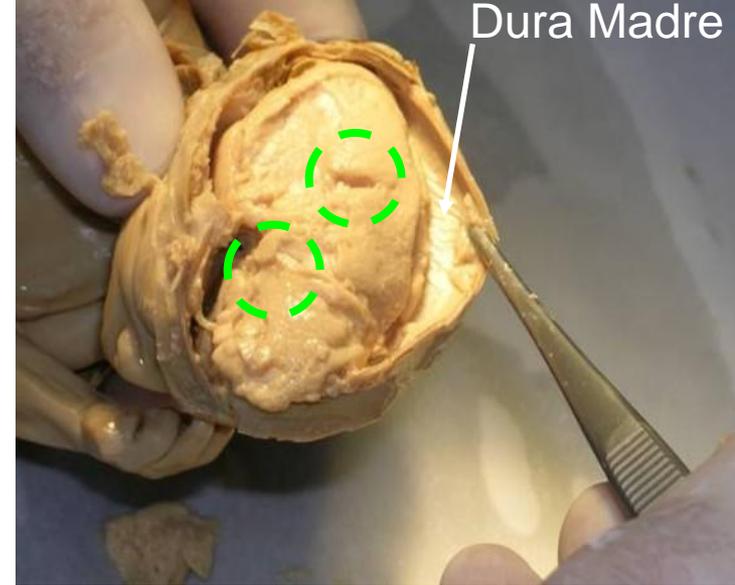

Dura Madre

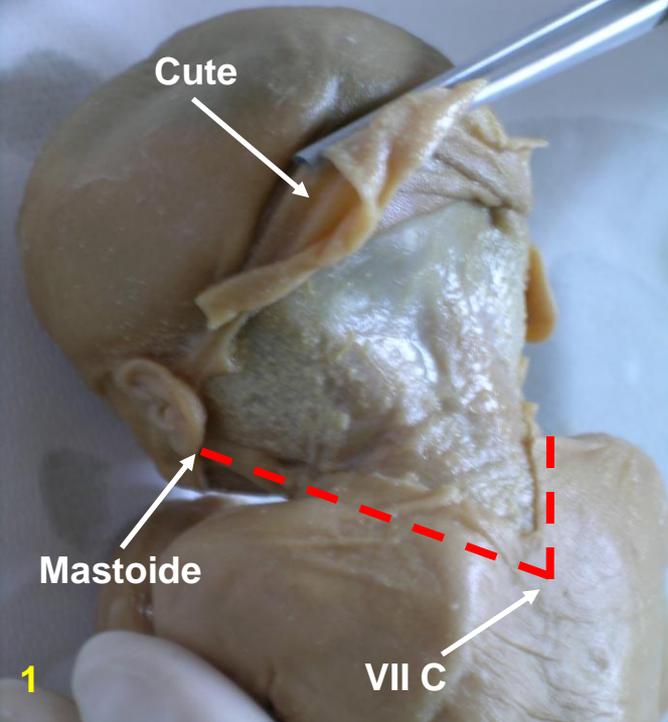

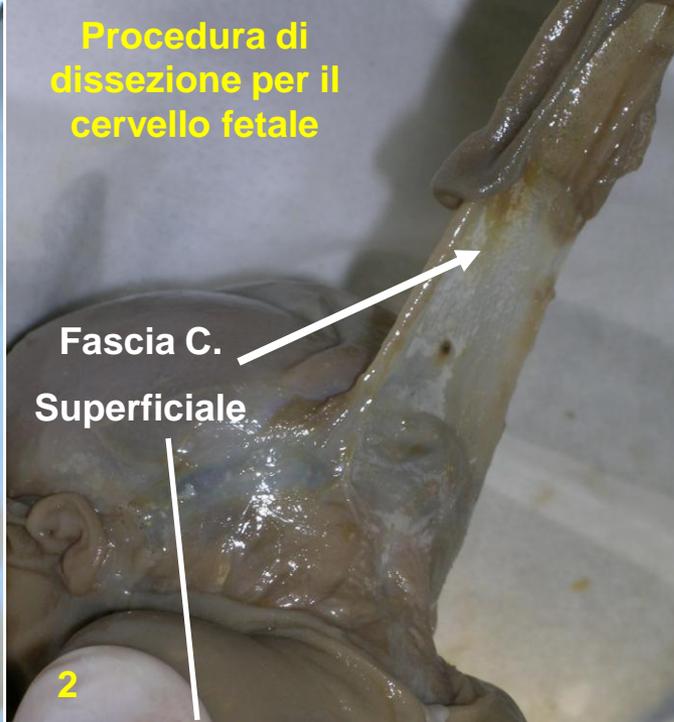

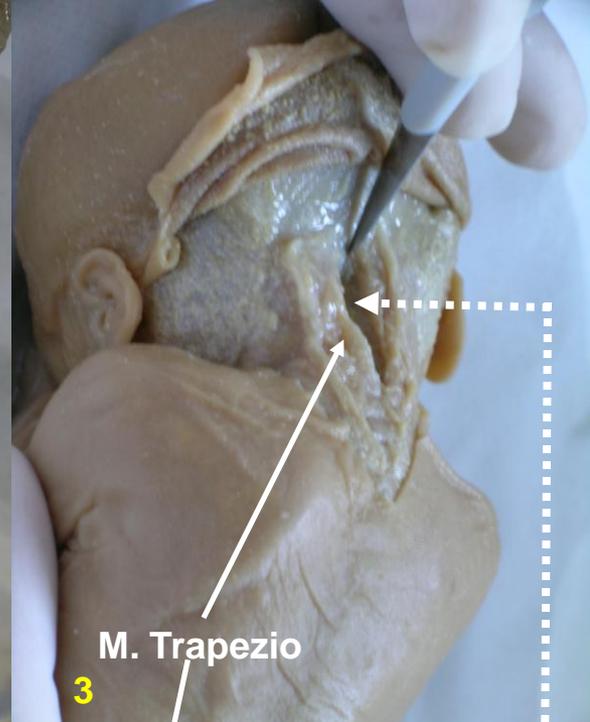

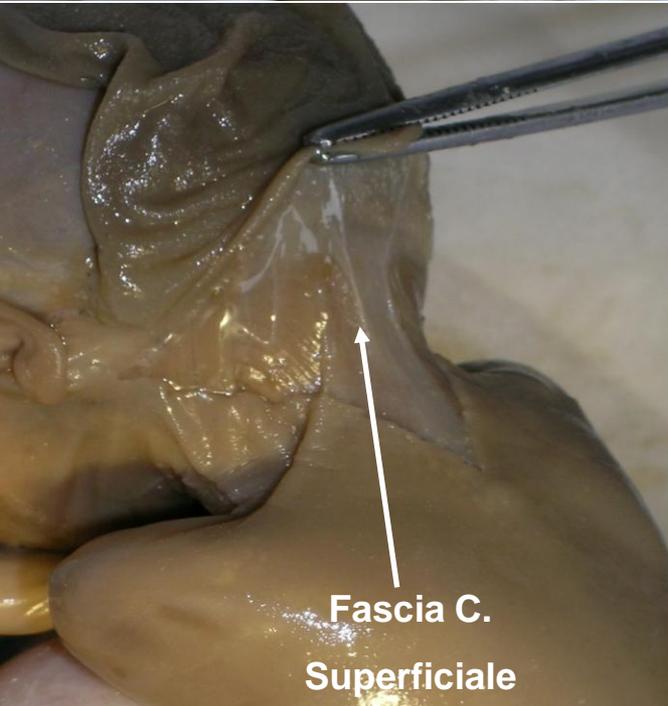

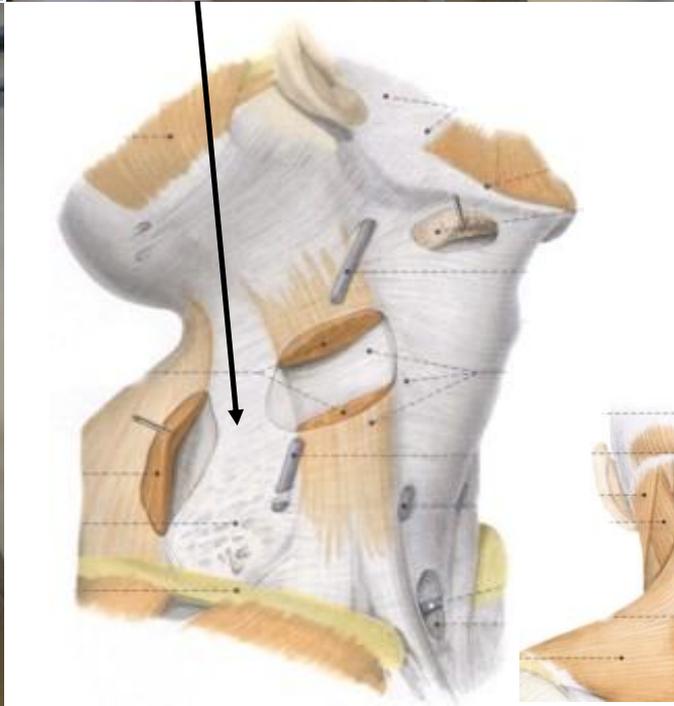

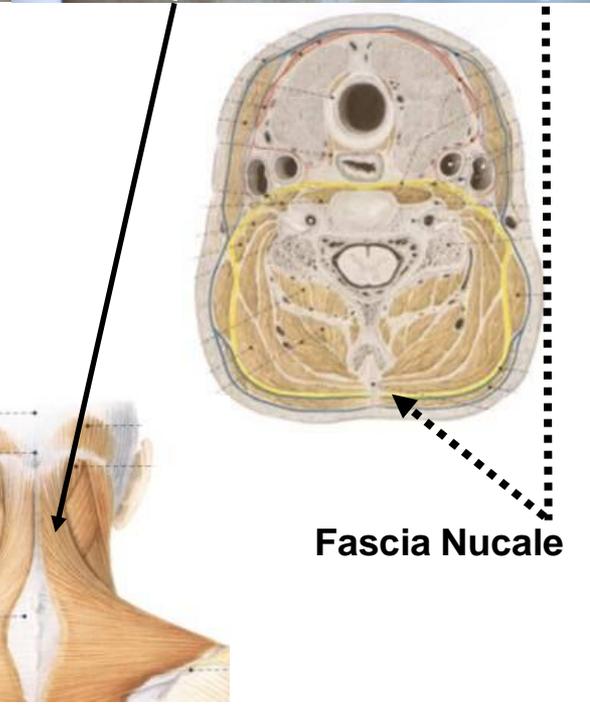

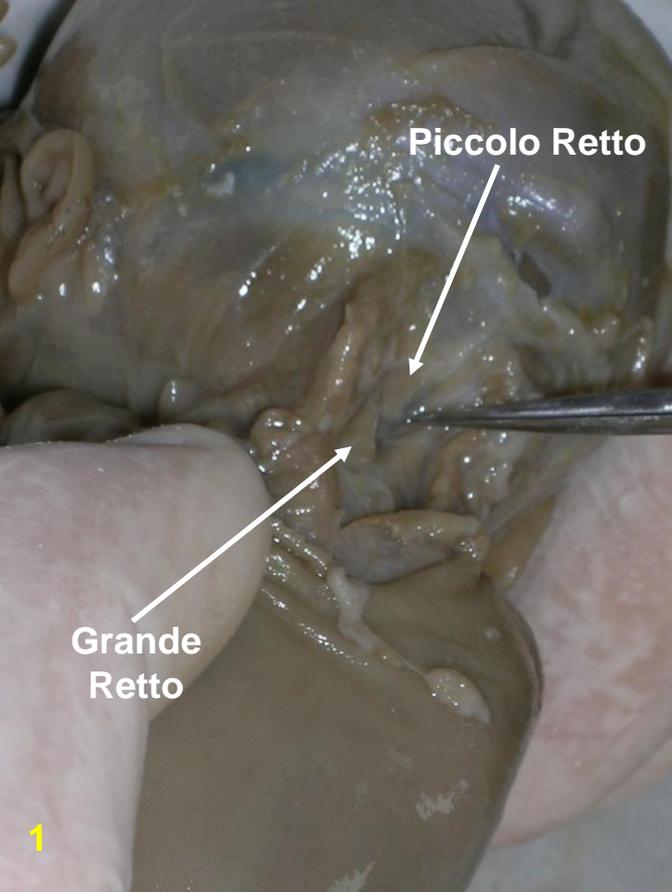

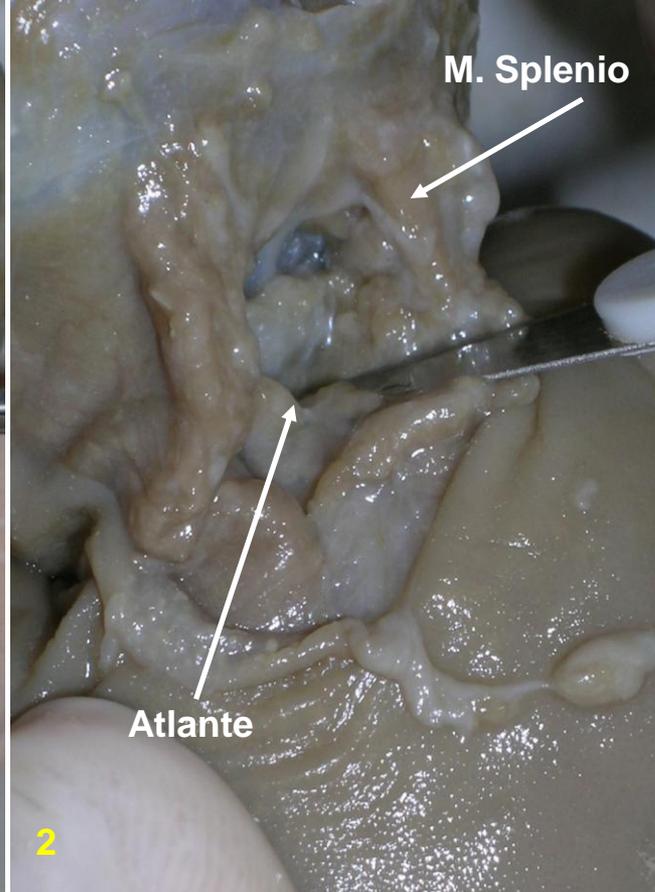

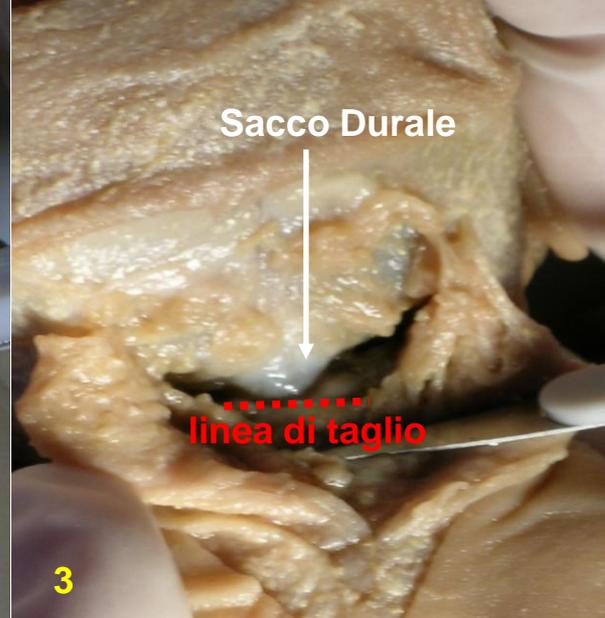

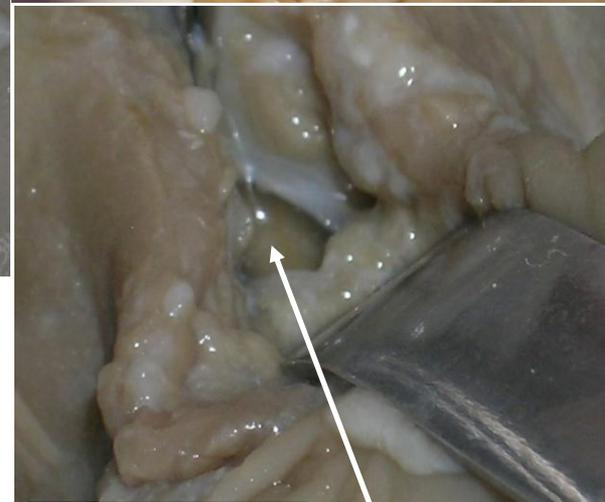

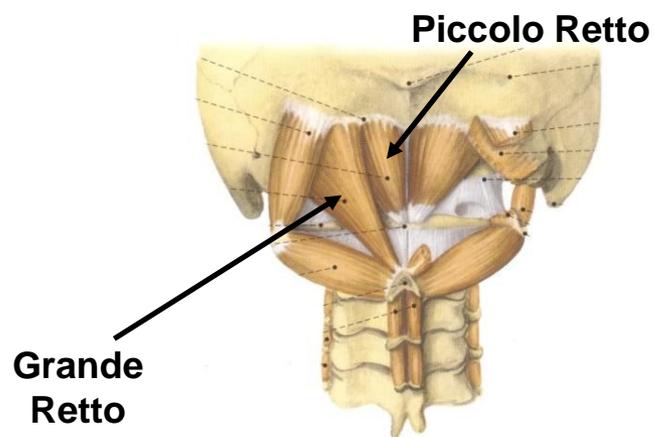

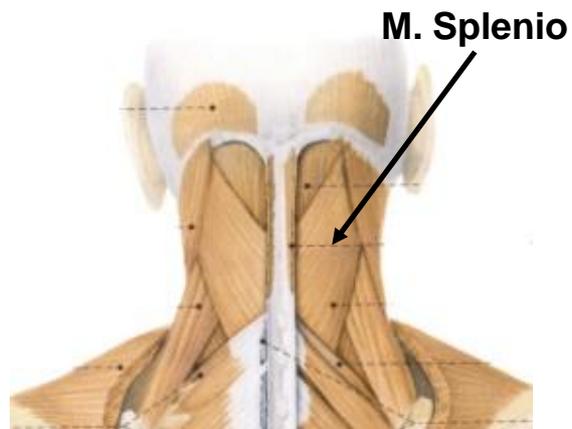

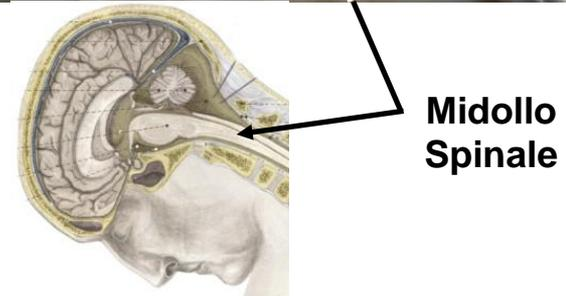

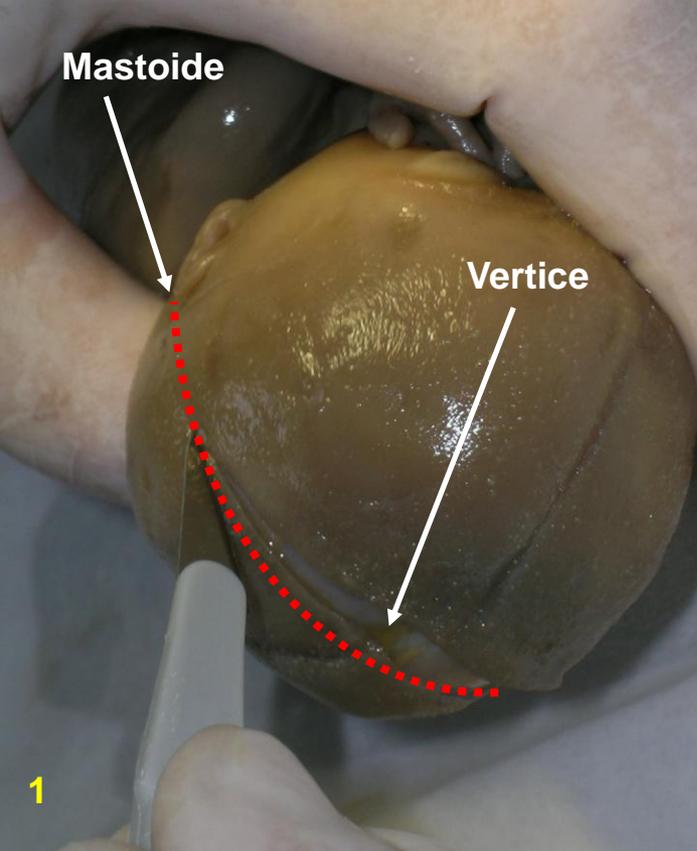

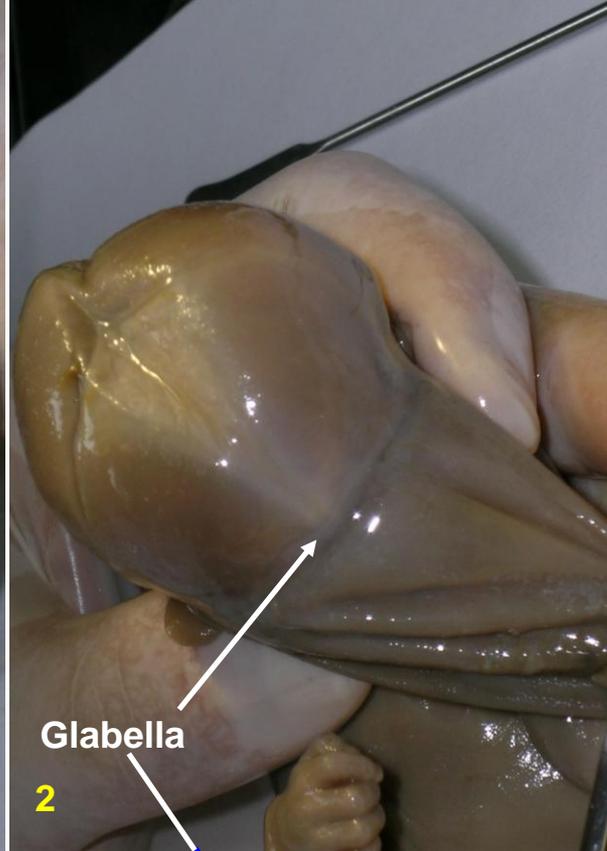

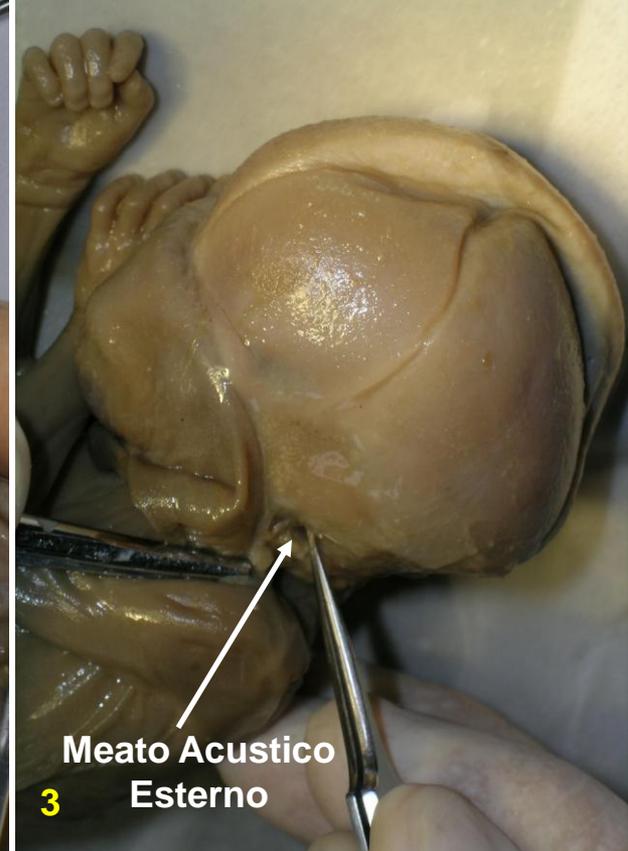

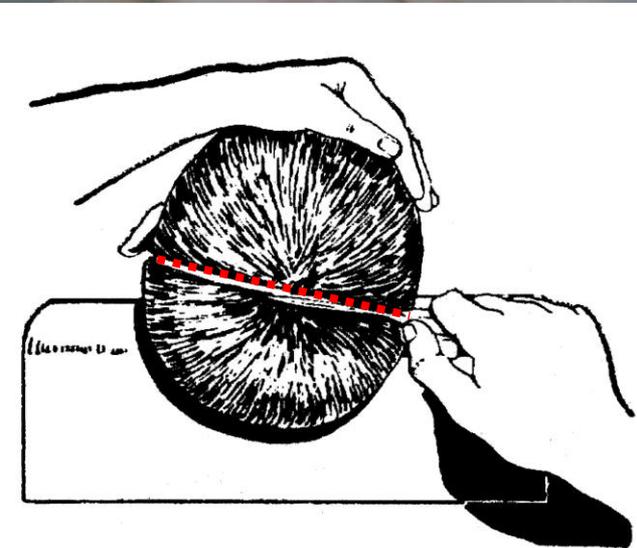

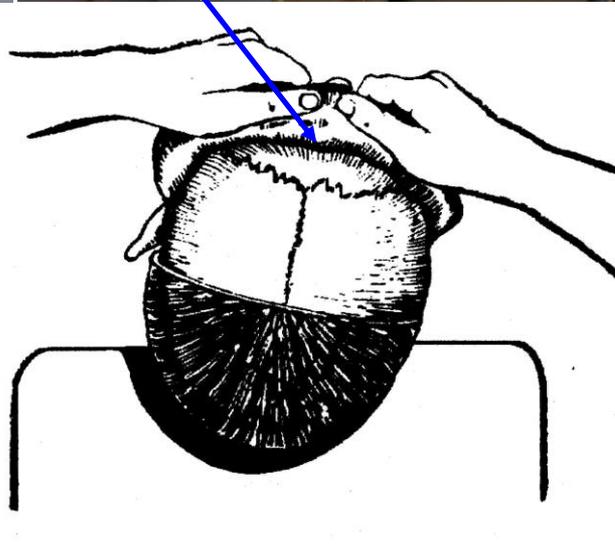

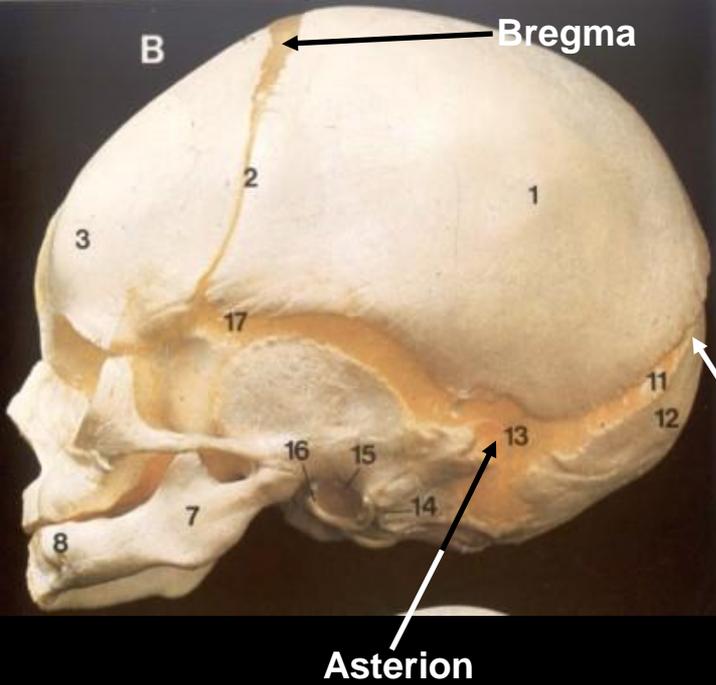

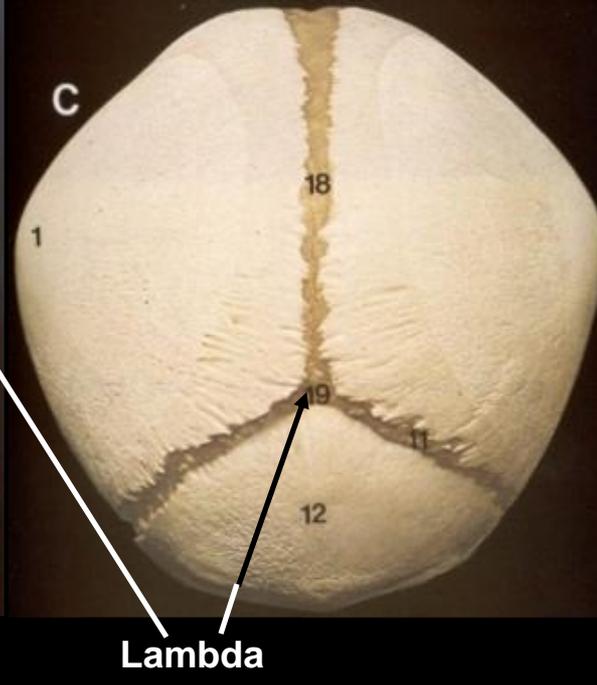

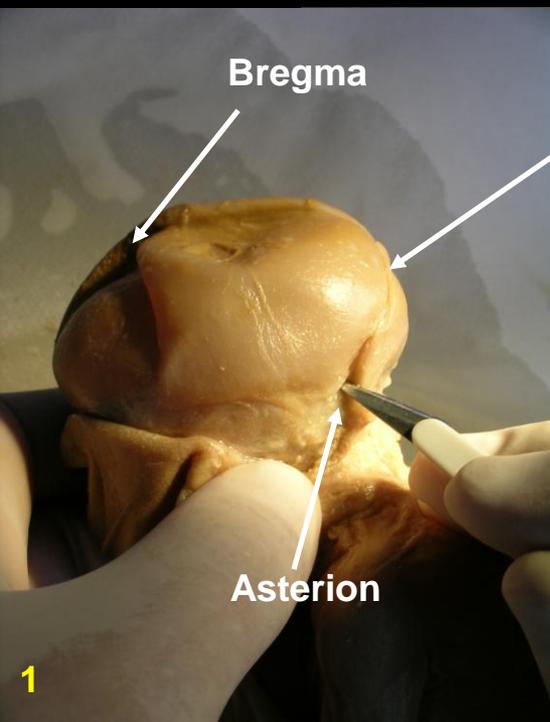

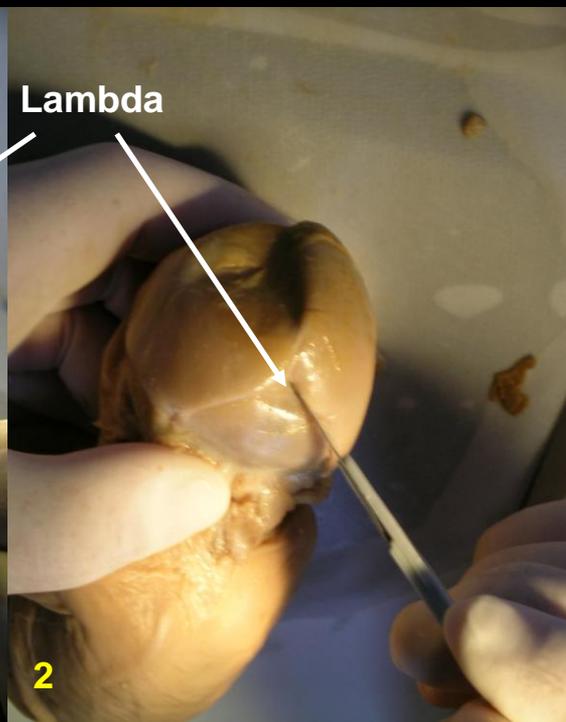

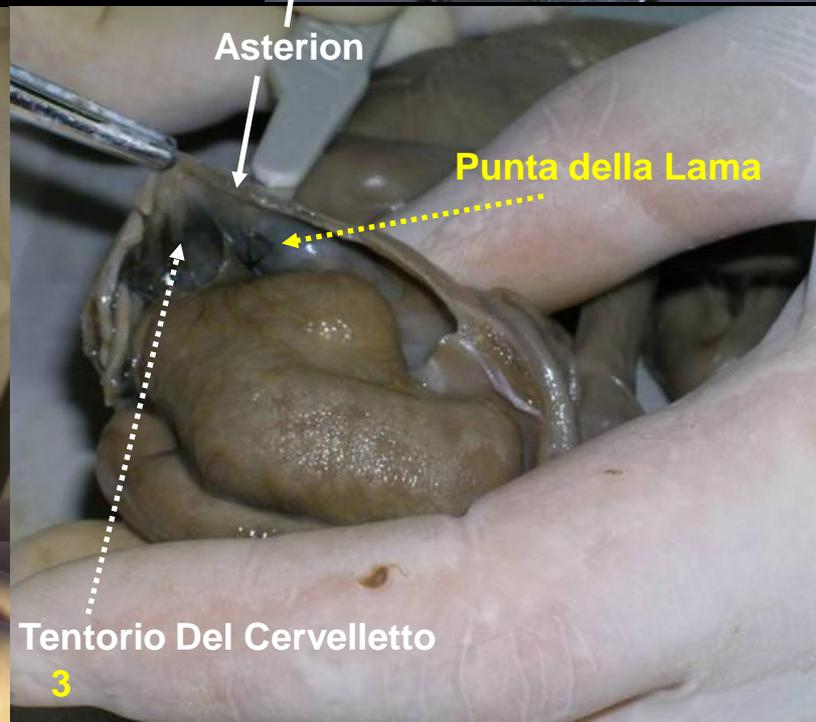

**Seno Sagittale Sup.**



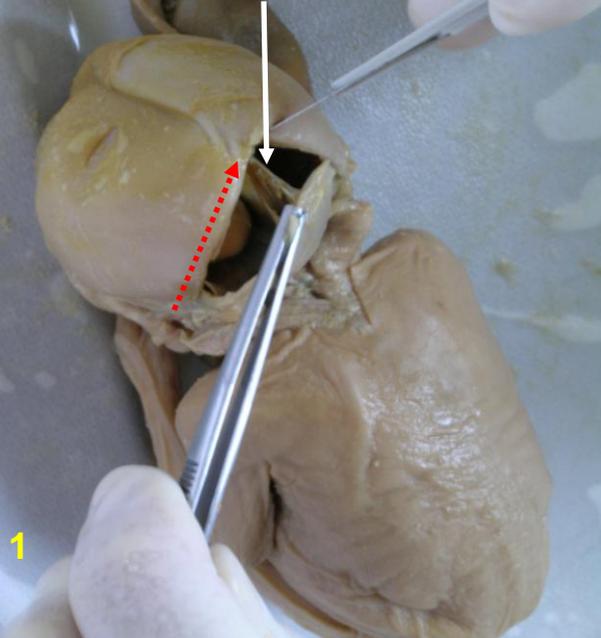

**Inserzione del Tentorio**

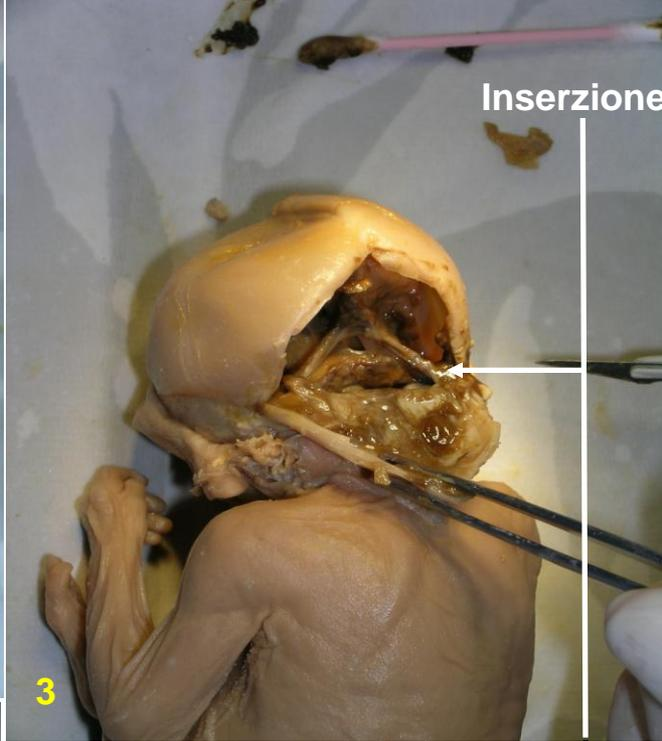

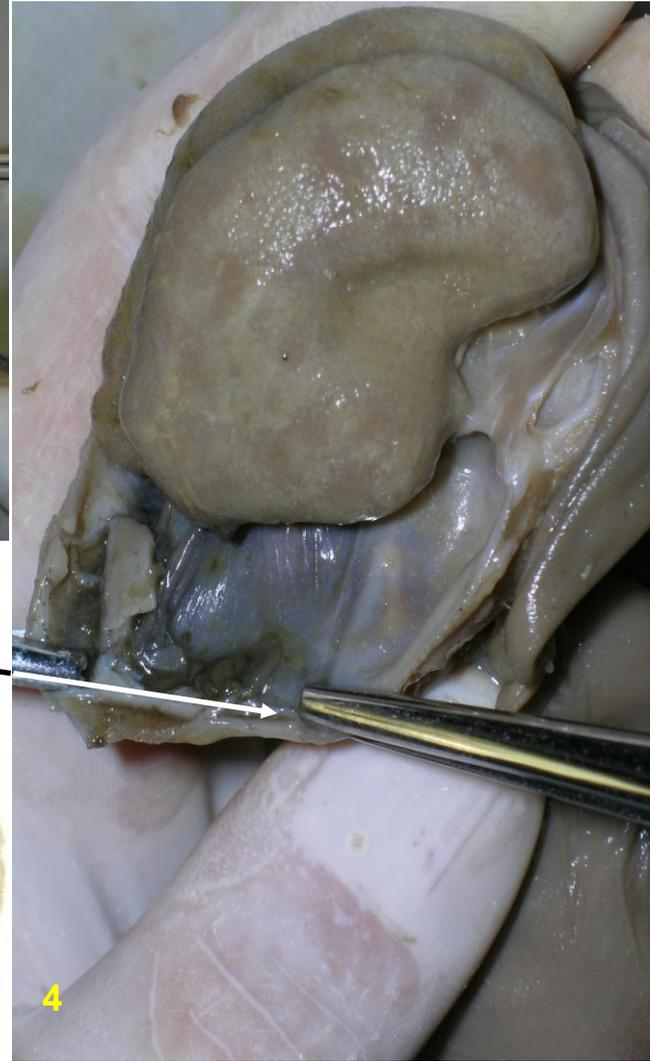

**Seno Sagittale Sup.**



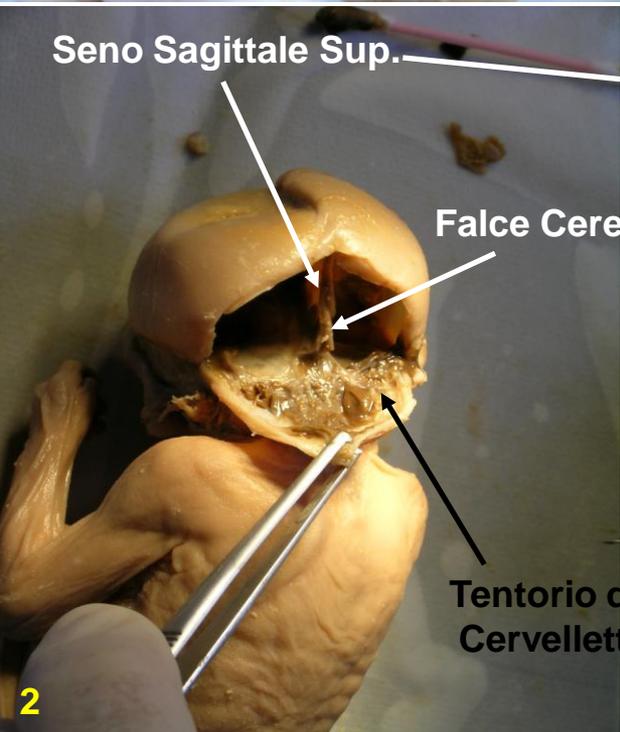

**Falce Cerebrale**

**Tentorio del  
Cervelletto**





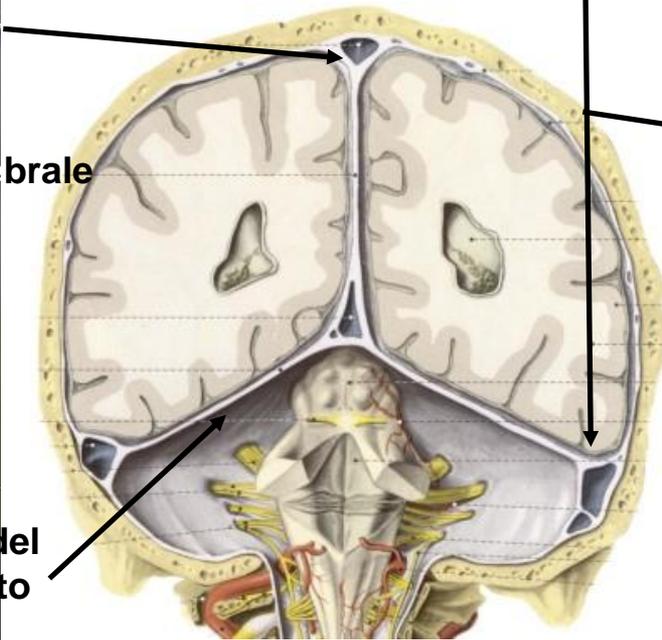

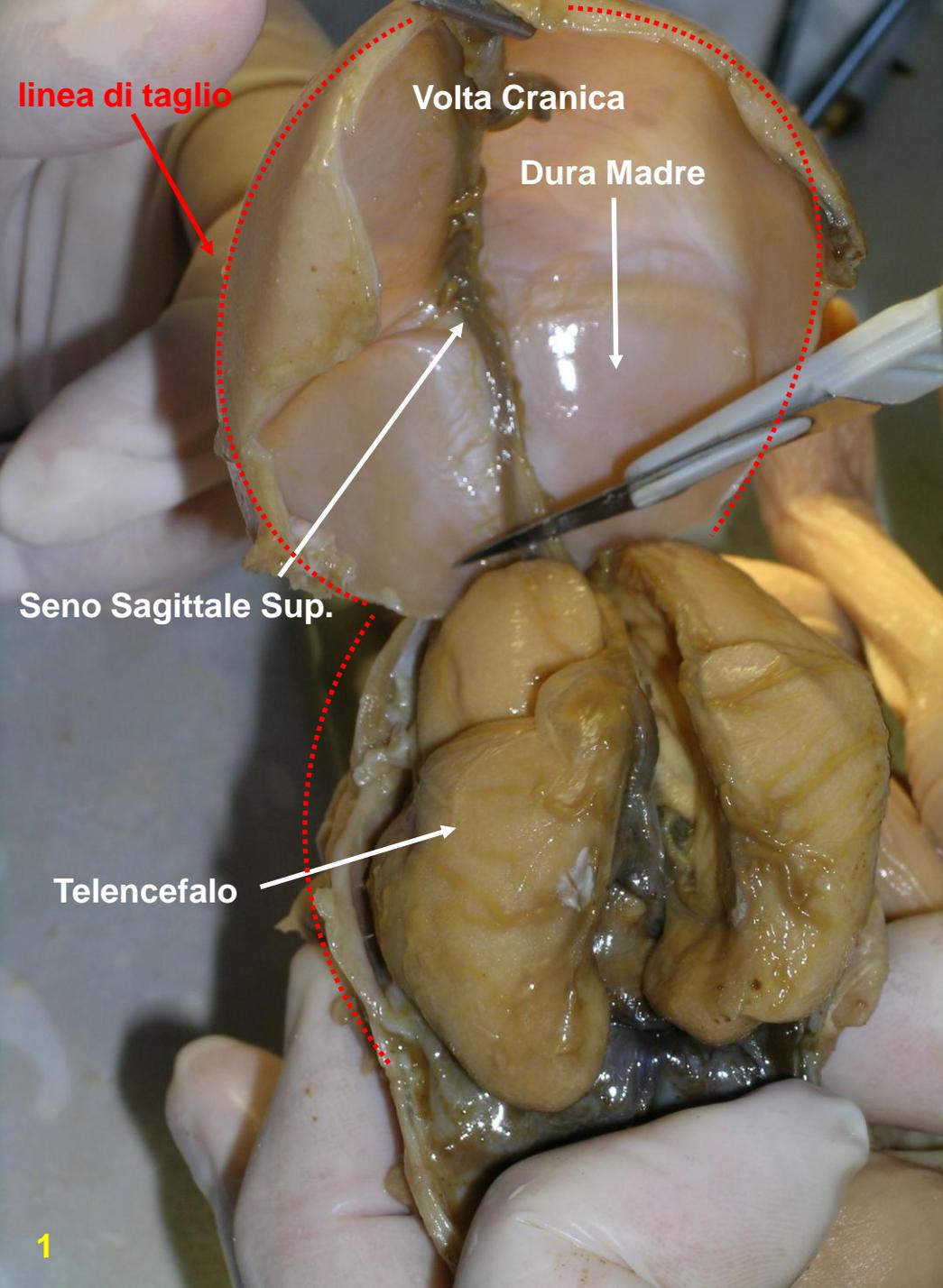

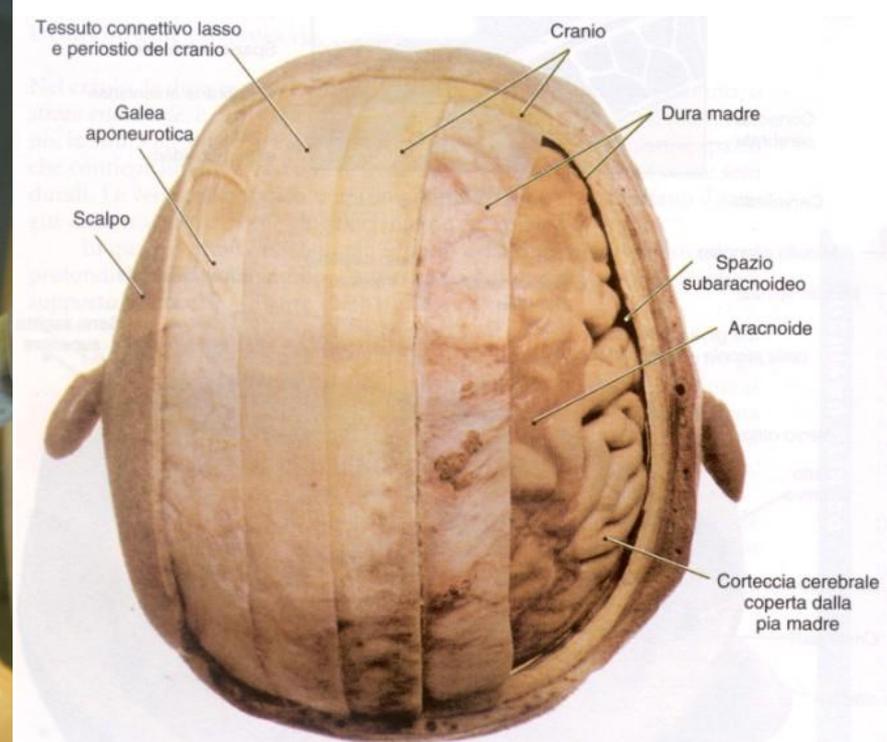

**volta cranica nell'adulto**

